



## Review Article

# A systematic review of the impact of abdominal compression and breath-hold techniques on motion, inter-fraction set-up errors, and intra-fraction errors in patients with hepatobiliary and pancreatic malignancies

Amanda Webster<sup>a,b,\*</sup>, Yemurai Mundora<sup>a</sup>, Catharine H. Clark<sup>b,c,d</sup>, Maria A. Hawkins<sup>a,b</sup>

<sup>a</sup> Cancer Division, University College London Hospitals NHS Foundation Trust, London, UK

<sup>b</sup> Department of Medical Physics and Biomedical Engineering, University College London, London, UK

<sup>c</sup> Radiotherapy Physics, University College London Hospitals NHS Foundation Trust, London, UK

<sup>d</sup> National Physical Laboratory, Teddington, UK

## ARTICLE INFO

## Keywords:

Hepatobiliary malignancies  
Pancreatic malignancies  
Systematic review  
Motion management  
Motion mitigation

## ABSTRACT

**Background and purpose:** Reducing motion is vital when radiotherapy is used to treat patients with hepatobiliary (HPB) and pancreatic malignancies. Abdominal compression (AC) and breath-hold (BH) techniques aim to minimise respiratory motion, yet their adoption remains limited, and practices vary. This review examines the impact of AC and BH on motion, set-up errors, and patient tolerability in HPB and pancreatic patients.

**Materials and methods:** This systematic review, conducted using PRISMA and PICOS criteria, includes publications from January 2015 to February 2023. Eligible studies focused on AC and BH interventions in adults with HPB and pancreatic malignancies. Endpoints examined motion, set-up errors, intra-fraction errors, and patient tolerability. Due to study heterogeneity, Synthesis Without Meta-Analysis was used, and a 5 mm threshold assessed the impact of motion mitigation.

**Results:** In forty studies, 14 explored AC and 26 BH, with 20 on HPB, 13 on pancreatic, and 7 on mixed cohorts. Six studied pre-treatment, 22 inter/intra-fraction errors, and 12 both. Six AC pre-treatment studies showed > 5 mm motion, and 4 BH and 2 AC studies reported > 5 mm inter-fraction errors. Compression studies commonly investigated the arch and belt, and DIBH was the predominant BH technique. No studies compared AC and BH. There was variation in the techniques, and several studies did not follow standardised error reporting. Patient experience and tolerability were under-reported.

**Conclusion:** The results indicate that AC effectively reduces motion, but its effectiveness may vary between patients. BH can immobilise motion; however, it can be inconsistent between fractions. The review underscores the need for larger, standardised studies and emphasizes the importance of considering the patient's perspective for tailored treatments.

## Introduction

Patients with abdominal malignancies, including hepatobiliary (HPB) and pancreatic malignancies, exhibit some of the lowest rates of 5-year survival compared to other tumour sites [1,2]. Advances in radiotherapy technology permit the delivery of stereotactic body radiotherapy (SBRT) and proton beam radiotherapy (PBT) to HPB and pancreatic patients [3–12]. However, there are challenges in tumour visualisation, the proximity of the radiosensitive gastrointestinal (GI)

tract and the need to deliver a high dose to cure these malignancies [8–18]. Addressing motion is key to tackling these challenges [8–12,18–22]. Motion can include respiration, peristalsis, and gastric filling [20,22–28]. Respiration motion is generally the largest source of motion and may be in the order of centimetres, with the craniocaudal direction often being the most affected [21,29,30]. Motion can be accounted for by using techniques such as gating, an internal target volume (ITV), mid-ventilation and tracking [23]. However, the challenges remain as the visualisation is often difficult due to imaging

\* Corresponding author.

E-mail address: [Amanda.webster2@nhs.net](mailto:Amanda.webster2@nhs.net) (A. Webster).

<https://doi.org/10.1016/j.radonc.2024.110581>

Received 24 January 2024; Received in revised form 12 September 2024; Accepted 5 October 2024

Available online 10 October 2024

0167-8140/© 2024 The Authors. Published by Elsevier B.V. This is an open access article under the CC BY license (<http://creativecommons.org/licenses/by/4.0/>).

artefacts [19,31] and margins are required for many of these approaches [23], which hinders the delivery of high doses [32,33].

Motion can be minimised by utilising two respiratory motion mitigation approaches Abdominal Compression (AC) and Breath Hold (BH). Abdominal compression involves the application of external pressure to the abdominal region during pre-treatment and treatment sessions. This pressure aims to minimise organ motion, specifically by reducing respiratory motion [34–36]. Different devices can be utilised for AC, including arches/plates, belts/bands, corsets, shells and immobilising the patient in the prone position [37–43]. The challenge with AC is whether it can effectively minimise motion for each patient, both at pre-treatment and during treatment [36,44,45], and whether they can tolerate the equipment. Breath-hold requires patients to hold their breath at a specific point in the respiratory cycle. The patient can be instructed to hold their breath within a phase of inhaling or exhaling. Both approaches can be deep or extended [46]. Equipment, such as audiovisual feedback systems and external surrogates, can be employed to guide patients into a voluntary BH, thus relying on the patient achieving the BH [46]. Alternatively, patients can enter BH with the help of machine-assisted systems using spirometers [46], or less commonly, mechanical ventilation [47]. The challenge with BH lies in its ability to hold the patient at the same level of BH (phase and amplitude of the breathing cycle) on each occasion [48].

Recent surveys have highlighted that the adoption of motion mitigation approaches remains low, especially in abdominal radiotherapy [49–51]. From the patient’s perspective, both approaches require them to tolerate additional equipment and procedures compared to standard radiotherapy immobilisation. BH techniques require active participation from the patient to hold their breath and maintain this, whereas the patient must tolerate the compression equipment for AC techniques.

Overall, the literature lacks systematic reviews addressing AC and BH’s effectiveness on radiotherapy pre-treatment and treatment errors in patients with abdominal malignancies. The patient perspective of motion mitigation has also not been addressed. Thus, this systematic review aims to assess AC and BH techniques’ impact on motion and set-up consistency in patients with HPB and pancreatic malignancies. Specifically, motion and set-up consistency errors primarily encompass motion, online inter-fraction set-up errors and intra-fraction motion [52,53]. The secondary aim is to assess the patient experience.

Materials and methods

Overview

This systematic review was conducted according to the preferred Reporting Items for Systematic Reviews and Meta-Analyses (PRISMA). The protocol was registered at <https://www.crd.york.ac.uk/PROSPERO/> (Review registry CRD4202127784). The review question was developed using the PICOS framework, as shown in Table 1.

**Table 1**  
PICOS framework of motion mitigation interventions in patients receiving HPB or pancreatic radiotherapy.

|              |                                                                                                                                                                                                                     |
|--------------|---------------------------------------------------------------------------------------------------------------------------------------------------------------------------------------------------------------------|
| Population   | Hepatobiliary patients, pancreatic patients, radiotherapy (including photons and protons), stereotactic radiotherapy (SABR/SBRT)                                                                                    |
| Intervention | Motion mitigation approaches, including abdominal compression and breath-hold                                                                                                                                       |
| Comparators  | No motion mitigation, free breathing                                                                                                                                                                                |
| Outcomes     | Measurements of motion at pre-treatment, online inter-fraction set-up errors, and intra-fraction motion on the liver, pancreas, or an appropriate surrogateReports of patient experience, comfort, and tolerability |
| Study Design | Randomised controlled trials, non-randomised experimental studies, cohort studies and retrospective reviews                                                                                                         |

Literature search

The literature search was performed using CINAHL, Embase, EMCare and MEDLINE. The search strategy for Ovid MEDLINE is included in the [supplementary material](#). The search terms were modified as appropriate for each database. The reference lists of relevant studies were also searched. Studies published in English from January 2015 until February 2023 were included. All studies assessing motion and the associated errors during radiotherapy were eligible, regardless of study design (retrospective or prospective). Grey literature, such as unpublished studies, abstracts, and conference posters without adequate detail, were excluded. The search terms included all abdominal tumour sites, but only HPB and pancreatic studies were included.

Eligibility criteria

The inclusion criteria were adults (over 18 years of age) with hepatobiliary and pancreatic malignancies receiving radiotherapy using a motion mitigation intervention. SBRT/SABR treatments were included. Motion mitigation was considered to require a patient to tolerate additional equipment and procedures compared to standard radiotherapy immobilisation, namely abdominal compression and breath-hold. The exclusion criteria were volunteers, simulated studies, studies when the measurements were not taken on the liver, pancreas or an appropriate surrogate, studies in the prone position and phantom studies.

Defined endpoints

The primary study endpoints encompassed motion and the consistency of an Image-Guided Radiation Therapy (IGRT) match structure, which was defined as the treatment target and/or relevant surrogates (e.g., dome of the diaphragm, fiducials, or radio-opaque markers). Treatment target surrogates were accepted due to challenges visualising abdominal malignancies on X-ray imaging. This is due to tumour size, location, density, contrast, overlapping anatomy and motion artefacts [16,17,54]. Parameters including pre-treatment motion, online inter-fraction setup errors, and intra-fraction motion were evaluated to assess inconsistencies. BH can have two intra-fraction motion components, including 1) Intra-BH variation within a single breath-hold and 2) BH-to-BH variation from one breath-hold to the next within one treatment fraction [46]. This systematic review does not address these components separately. According to geometric uncertainty guidance [52,53], studies should report the mean, systematic, and random components of these errors in the anterior/posterior, left/right and superior/inferior directions. However, studies using different approaches, such as the median and range, were also included. The secondary endpoint of patient experience, comfort and tolerability of the motion mitigation equipment was also included. The information was manually extracted from the selected studies’ text with no standardised measure to assess this.

Screening

The articles were screened for duplication. Two reviewers (AW and YM) performed the initial study selections. Next, the two reviewers independently examined the full text of all articles identified using the PICOS framework (Table 1). Results were then compared, and disagreements were discussed and resolved by consensus. Five studies were discussed with a third reviewer (CC) to check if they should be included in the review. A PRISMA flow chart of the study selection procedure was produced, Fig. 1.

Data extraction

Two reviewers (AW and YM) independently extracted information, including surname, year, baseline characteristics, motion mitigation

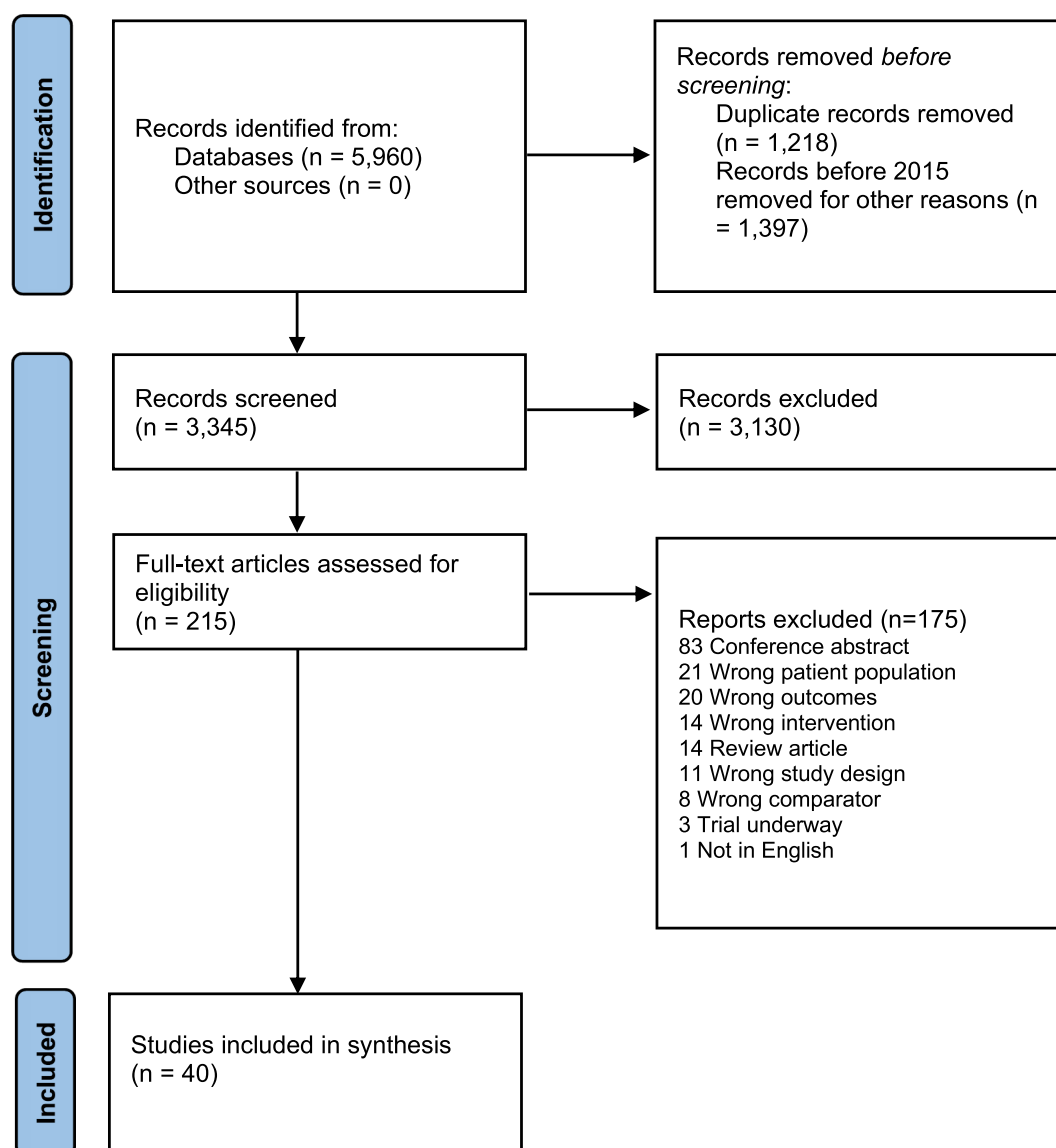

Fig. 1. PRISMA flow chart of the study selection procedure.

approach, whether breath-hold was assisted, IGRT match structure, pre-treatment or on-treatment measurement, and imaging equipment. For the primary endpoint, the motion at pre-treatment, inter-fraction set-up errors, and intra-fraction motion were extracted. Additionally, reports of patient experiences were extracted from the studies that met the primary endpoint. Disagreements were discussed and resolved by consensus.

#### Quality assessment

Two authors (AW and YM) completed the quality assessment. The Cochrane Handbook for Systematic Reviews of Interventions and the Risk of Bias Guidance was adapted [55]. The adapted tool used six domains to rank bias as low, medium, or high risk. These domains include selection bias, performance bias, detection bias, attrition bias, reporting bias, and others.

#### Data synthesis

Heterogeneity in study outcomes precluded meta-analyses and statistical synthesis. Therefore, a synthesis without meta-analysis (SWiM) was utilised [56]. Textual summaries of the included studies were used to aid the synthesis process. The SWiM checklist can be found in the

supplementary material. Studies reporting motion or errors exceeding 5 mm for metrics such as mean (M), standard deviation (SD), median, or similar measurements were specifically identified. 5 mm was chosen as patients are considered to have very mobile tumours if motion > 5 mm [46] and it is a tolerance commonly utilised when assessing motion [28]. This threshold is clinically relevant but also pragmatic, considering the inherent heterogeneity in study outcomes and the elevated risk of bias in studies.

#### Results

Between January 2015 and February 2023, forty relevant studies were retrieved. Out of these, 14 studies explored compression techniques [37,39,43,57–67] and 26 focused on breath-hold techniques [68–93] (Table 2). No studies compared compression versus breath-hold. There were 20 studies focused on HPB patients [37,43,58–61,64,67,69,70,72,76,78–80,82,83,85,91,92], 13 studies focused on pancreatic patients [39,62,63,66,73,74,77,81,84,86, 88,90,93] and 7 studies focused on patients with abdominal malignancies (mainly HPB and pancreas patients) [57,65,68,71,75,87,89]. Six studies measured motion at pre-treatment [37,39,60,64,71,79], 22 studies measured inter and/or intra-fraction errors on treatment

**Table 2**

Summary of all studies meeting inclusion criteria for systematic review.

| Author & year                   | Total No. of patients | Treatment site                                   | Motion mitigation                                      | Assisted or unassisted BH | IGRT match structure                                     | Pre or on-treatment measure | Imaging equipment                            |
|---------------------------------|-----------------------|--------------------------------------------------|--------------------------------------------------------|---------------------------|----------------------------------------------------------|-----------------------------|----------------------------------------------|
| Boda-Heggemann et al. 2019 [68] | 16                    | Abdominal patients (majority liver and pancreas) | Breath-hold<br><i>DIBH</i>                             | Assisted                  | Fiducials or liver contour                               | On-treatment                | CBCT and ultrasound                          |
| Brown et al. 2021 [69]          | 30                    | Liver                                            | Breath-hold<br><i>DIBH</i><br><i>endEBH</i>            | Assisted                  | Diaphragm position                                       | On-treatment                | CBCT                                         |
| Campbell et al. 2017 [62]       | 19                    | Pancreas                                         | Compression<br><i>Belt</i><br><i>Free breathing</i>    |                           | Fiducials in pancreas                                    | On-treatment                | CBCT                                         |
| Choi et. al. 2019 [70]          | 69                    | Liver                                            | Breath-hold<br><i>DIBH</i>                             | Unassisted                | Liver contour                                            | On-treatment                | CT on rails                                  |
| Chu et al. 2019 [57]            | 72                    | Abdominal patients (majority liver and pancreas) | Compression<br><i>Arch</i><br><i>Free breathing</i>    |                           | Abdominal tumour                                         | On-treatment                | CBCT                                         |
| Dreher et al. 2018 [58]         | 54                    | Liver                                            | Compression<br><i>Arch</i><br><i>Low pressure foil</i> |                           | Bony anatomy and liver contour                           | Both                        | CT and CBCT                                  |
| Farrugia et al. 2021 [71]       | 19                    | Abdominal patients (majority liver and pancreas) | Breath-hold<br><i>DIBH</i><br><i>EBH</i><br><i>IBH</i> | Assisted                  | Abdominal tumour if visualised, or fiducial or diaphragm | Pre-treatment               | kV fluoroscopy                               |
| Fu et al. 2022 [72]             | 13                    | Liver                                            | Breath-hold<br><i>EBH</i>                              | Unassisted                | Bony anatomy and diaphragm                               | On-treatment                | CBCT                                         |
| Grimbergen et al. 2022 [66]     | 13                    | Pancreas                                         | Compression<br><i>Corset</i>                           |                           | Pancreas GTV                                             | On-treatment                | MRI: coronal and sagittal cine MRI           |
| Han-Oh et al. 2021 [73]         | 20                    | Pancreas                                         | Breath-hold<br><i>DIBH</i>                             | Assisted                  | Fiducials in pancreas                                    | Both                        | CT and CBCT                                  |
| Hashimoto et al. 2019 [43]      | 324                   | Liver                                            | Compression<br><i>Shell</i>                            |                           | Fiducials in liver                                       | Both                        | 4DCT and fluoroscopy                         |
| Hill et al. 2021 [74]           | 30                    | Pancreas                                         | Breath-hold<br><i>DIBH</i>                             | Assisted                  | Fiducials in pancreas                                    | On-treatment                | CBCT                                         |
| Hu et al. 2016 [37]             | 72                    | Liver                                            | Compression<br><i>Arch</i><br><i>Free breathing</i>    |                           | Liver contour                                            | Pre-treatment               | 4DCT                                         |
| Hu et al. 2017 [60]             | 99                    | Liver                                            | Compression<br><i>Arch</i><br><i>Free breathing</i>    |                           | Liver contour                                            | Pre-treatment               | 4DCT                                         |
| Hu et al. 2017 [59]             | 42                    | Liver                                            | Compression<br><i>Arch</i><br><i>Free breathing</i>    |                           | Liver contour                                            | Both                        | 4DCT and MVCT                                |
| Huang et al. 2020 [75]          | 42                    | Abdominal patients (majority liver and pancreas) | Breath-hold<br><i>DIBH</i>                             | Assisted                  | Fiducials in abdomen or liver contour                    | On-treatment                | CBCT and kV/kV                               |
| Kawahara et al. 2018 [76]       | 59                    | Liver                                            | Breath-hold<br><i>EBH</i>                              | Unassisted                | Bony anatomy and diaphragm                               | On-treatment                | CBCT and kV/kV                               |
| Lens et al. 2016 [77]           | 12                    | Pancreas                                         | Breath-hold<br><i>DIBH</i>                             | Assisted                  | Fiducials in pancreas                                    | On-treatment                | CBCT and fluoroscopy                         |
| Lu et al. 2018 [78]             | 19                    | Liver                                            | Breath-hold<br><i>DIBH</i>                             | Assisted                  | Bony anatomy and liver tumour                            | Both                        | CT and CBCT                                  |
| Lu et al. 2020 [79]             | 44                    | Liver                                            | Breath-hold<br><i>DIBH</i>                             | Assisted                  | Liver contour                                            | Pre-treatment               | CT                                           |
| Mast et al. 2018 [80]           | 20                    | Liver                                            | Breath-hold<br><i>DIBH</i>                             | Assisted                  | Bony anatomy and liver contour                           | Both                        | CT and CBCT                                  |
| Miura et al. 2021 [91]          | 17                    | Liver                                            | Breath-hold<br><i>EBH</i>                              | Unassisted                | Liver contour                                            | Both                        | CT and CBCT                                  |
| Nakamura et al. 2015 [81]       | 11                    | Pancreas                                         | Breath-hold<br><i>endEBH</i>                           | Unassisted                | Bony anatomy and pancreas                                | On-treatment                | CBCT and kV/kV                               |
| Naumann et al. 2020 [92]        | 7                     | Liver                                            | Breath-hold<br><i>DIBH</i>                             | Unassisted                | Liver contour                                            | On-treatment                | CBCT                                         |
| Oliver et al. 2021 [82]         | 18                    | Liver                                            | Breath-hold<br><i>deep EBH DIBH</i>                    | Unassisted                | Diaphragm                                                | On-treatment                | CBCT                                         |
| Placidi et al. 2020 [93]        | 8                     | Pancreas                                         | Breath-hold<br><i>DIBH</i>                             | Unassisted                | Pancreas GTV                                             | On-treatment                | MRI: 3DMRI                                   |
| Qiu et al. 2016 [83]            | 9                     | Liver                                            | Breath-hold<br><i>deepEBH</i>                          | Unassisted                | Liver contour                                            | On-treatment                | CBCT                                         |
| Sasaki et al. 2020 [84]         | 10                    | Pancreas                                         | Breath-hold<br><i>endEBH</i>                           | Unassisted                | Fiducials in pancreas                                    | On-treatment                | CBCT and kV/kV                               |
| Schneider et al. 2023 [39]      | 12                    | Pancreas                                         | Compression<br><i>Corset</i><br><i>Free breathing</i>  |                           | Pancreas GTV                                             | Pre-treatment               | MRI: coronal and sagittal cine MRI and 4DMRI |

(continued on next page)

Table 2 (continued)

| Author & year                | Total No. of patients | Treatment site                                   | Motion mitigation               | Assisted or unassisted BH | IGRT match structure  | Pre or on-treatment measure | Imaging equipment       |
|------------------------------|-----------------------|--------------------------------------------------|---------------------------------|---------------------------|-----------------------|-----------------------------|-------------------------|
| Sevillano et al.2020 [67]    | 13                    | Liver                                            | Compression Shell               |                           | Fiducials in liver    | Both                        | CT and fluoroscopy      |
| Shimohigashi et al.2017 [61] | 10                    | Liver                                            | Compression Arch with shell     |                           | Fiducials in liver    | Both                        | CT and 4DCBCT           |
| Stick et al.2020 [85]        | 10                    | Liver                                            | Breath-hold DIBH                | Unassisted                | Fiducials in liver    | Both                        | CT and CBCT             |
| Teboh et al.2020 [86]        | 19                    | Pancreas                                         | Breath-hold DIBH                | Assisted                  | Fiducials in pancreas | On-treatment                | CBCT and kV/kV          |
| Tyagi et al.2021 [63]        | 10                    | Pancreas                                         | Compression Belt Free breathing |                           | Pancreas GTV          | Both                        | MRI: cine MRI and 3DMRI |
| VanGelder et al.2018 [64]    | 15                    | Liver                                            | Compression Belt Free breathing |                           | Liver contour         | Pre-treatment               | 4DCT                    |
| Vogel et al.2018 [87]        | 13                    | Abdominal patients (majority liver and pancreas) | Breath-hold DIBH                | Assisted                  | Diaphragm position    | On-treatment                | Ultrasound              |
| Yorke et al.2016 [65]        | 19                    | Abdominal patients (majority liver and pancreas) | Compression Belt Free breathing |                           | Fiducials in abdomen  | Both                        | Fluoroscopy             |
| Zeng et al.2019 [90]         | 8                     | Pancreas                                         | Breath-hold DIBH                | Unassisted                | Fiducials in pancreas | On-treatment                | CBCT and kV/kV          |
| Zeng et al.2021 [88]         | 20                    | Pancreas                                         | Breath-hold DIBH                | Unassisted                | Fiducials in pancreas | On-treatment                | CBCT and kV/kV          |
| Zeng et al.2022 [89]         | 14                    | Abdominal patients (majority liver and pancreas) | Breath-hold DIBH                | Unassisted                | Fiducials in abdomen  | On-treatment                | kV/kV                   |

4DCT = 4-dimensional computed tomography.  
Assisted = utilizing spirometry-based equipment, e.g., ABC or SDX.  
CBCT = cone beam computed tomography.  
DIBH = deep inspiration breath-hold.  
EBH = expiration breath-hold.  
kV = kilovoltage image.  
kV/kV = 2D orthogonal imaging pair.  
Unassisted = breath-hold reliant on the patient.

[57,62,66,68–70,72,74–77,81–84,86–90,92,93], and 12 studies assessed uncertainties at both pre-treatment and on-treatment [43,58,59,61,63,65,67,73,78,80,85,91]. There was variation in the IGRT structure(s) used to assess uncertainties, and 17 studies used fiducials [43,61,62,65,67,68,73–77,84–86,88–90] and 23 studies did not [37,57–60,63,64,66,67,69–72,78–83,87,91–93].

The studies had a high risk of bias (see [supplementary material](#)). Only 12 studies included  $\geq 30$  patients [37,43,57–60,69,70,74–76,79].

A total of fourteen studies employed abdominal compression as a motion mitigation technique [37,39,43,57–67]. Among these studies, 6 investigated the compression arch [37,57–61], 4 the compression belt [62–65], 2 the compression corset [39,66], and 2 the compression shell [43,67]. Twenty-six studies focused on breath-hold techniques for motion mitigation [68–93]. Among these studies, 20 investigated DIBH [68,70,73–75,77–80,85–90,92,93], 4 studies used EBH [71,72,76,91], 3 studies used endEBH [69,81,84], and 2 studies used deepEBH [82,83]. Within the BH category, 3 studies directly compared different breath-hold techniques [69,71,82]. Twelve studies employed spirometers, including ABC and SDX only, assisting the patient in breath-hold control [68,69,71,73–75,77–80,86,87]. Fourteen studies used an voluntary BH technique [70,72,76,81–85,88–93].

Motion uncertainty, defined as an IGRT structure deviation greater than 5 mm, was reported in 8/20 (40 %) of HPB studies [37,59–61,64,67,91,92], 4/13 (31 %) of the pancreatic studies, and 1/7 (14 %) of the abdominal studies. [Tables 3–5](#) and the [supplementary material](#) highlight these studies.

Specifically, within the pre-treatment compression studies, there were 6 AC studies where motion was  $> 5$  mm [37,59–64,67,68,91–93]. This was in 4 compression arch studies [37,59–61], and 3 of these studies were from the same centre [37,59,60]. Two investigators

measured using the liver contour [37,59,60,64] and two using liver fiducials [61,67]. There was one compression shell study [67] and one compression belt study [64] when the motion exceeded 5 mm. One study emphasised the significance of the position of the arch in achieving effective motion mitigation [37]. None of the pre-treatment evaluations of BH studies reported motion exceeding 5 mm when BH was employed ([Table 3](#) and [supplementary material](#)).

Considering on-treatment, 2 AC and 4 BH studies reported inter-fraction uncertainty exceeding 5 mm [62,63,68,91–93] ([Table 4](#) and [supplementary material](#)). The AC studies were both using the compression belt [62,63]. Three of the 4 BH studies that had errors exceeding 5 mm for inter-fraction uncertainties were in DIBH, and 1 was in EBH [68,91–93]. Three of the studies used voluntary BH [91–93] and 1 study used assisted BH [68]. One study used fiducials and/or the liver contour to match [68], 1 matched to the liver contour [91] 1 matched to fiducials in the pancreas [62] and 3 matched to the pancreas [63,92,93].

Intra-fraction motion was low ( $<5$ mm) in all abdominal compression studies that reported it ([Table 5](#) and [supplementary material](#)). There was one voluntary DIBH study that reported an intra-fraction uncertainty  $> 5$  mm [88]. The match structure used in this study was fiducials in the pancreas [88].

Guidance recommends that the mean, systematic and random error should be reported as a minimum [52]. Five studies did not report the mean [43,77,80,85,87], 5 studies did not report the systematic error [62,69,85,87,88], and 35 studies did not report the random error [37,39,57–69,71–77,79,81,82,84–93]. Nine studies reported the range [62,63,65,69,76,85,88,89], 2 that reported the median [63,85], 2 that reported the maximum [58,87] and 1 study that removed the error outliers (e.g., only reported errors within the mean 95 %) [39]. Additionally, different imaging modalities measured different values in the

**Table 3**

Studies with pre-treatment motion &gt; 5 mm.

| Author, year, study details                                                                                                | MM | Reported measurement of motion at pre-treatment on IGRT structure(s)                                                                                                                                                                                                             |                                                                                                                                                                                                                                      |                                                                                                                                                                                                                                                                  |
|----------------------------------------------------------------------------------------------------------------------------|----|----------------------------------------------------------------------------------------------------------------------------------------------------------------------------------------------------------------------------------------------------------------------------------|--------------------------------------------------------------------------------------------------------------------------------------------------------------------------------------------------------------------------------------|------------------------------------------------------------------------------------------------------------------------------------------------------------------------------------------------------------------------------------------------------------------|
|                                                                                                                            |    | Anterior-posterior direction                                                                                                                                                                                                                                                     | Right-left direction                                                                                                                                                                                                                 | Superior-inferior direction                                                                                                                                                                                                                                      |
| Hu et al. 2016 [37]<br>72 patients<br>Compression arch<br>Measurements of liver contour on 4DCT                            | AC | (n = 26) No compression<br>M = 10.94 mm<br>SD = 2.28 mm<br>(n = 19) Compression 1*<br><b><u>M = 5.81 mm</u></b><br>SD = 0.84 mm<br>(n = 16) Compression 2*<br><b><u>M = 8.50 mm</u></b><br>SD = 1.22 mm<br>(n = 11) Compression 3*<br><b><u>M = 10.99 mm</u></b><br>SD = 2.42 mm | (n = 26) No compression<br>M = 3.35 mm<br>SD = 1.55 mm<br>(n = 19) Compression 1*<br>M = 2.53 mm<br>SD = 0.93 mm<br>(n = 16) Compression 2*<br>M = 2.18 mm<br>SD = 0.72 mm<br>(n = 11) Compression 3*<br>M = 3.23 mm<br>SD = 1.47 mm | (n = 26) No compression<br>M = 9.53 mm<br>SD = 2.62 mm<br>(n = 19) Compression 1*<br>M = 4.53 mm<br>SD = 1.16 mm<br>(n = 16) Compression 2*<br><b><u>M = 7.56 mm</u></b><br>SD = 1.30 mm<br>(n = 11) Compression 3*<br><b><u>M = 9.95 mm</u></b><br>SD = 2.32 mm |
| Hu et al. 2017 [60]<br>99 patients<br>Compression arch<br>Measurements of liver contour on 4DCT                            | AC | (n = 53) No compression<br>M = 2.9 mm<br>SD = 1.4 mm<br>(n = 46) Compression<br>M = 2.3 mm<br>SD = 1.1 mm                                                                                                                                                                        | (n = 53) No compression<br>M = 3.1 mm<br>SD = 1.3 mm<br>(n = 46) Compression<br>M = 2.9 mm<br>SD = 1.2 mm                                                                                                                            | (n = 53) No compression<br>M = 9.9 mm<br>SD = 2.6<br>(n = 46) Compression<br><b><u>M = 5.3 mm</u></b><br>SD = 2.2 mm                                                                                                                                             |
| Hu et al. 2017 [59]<br>42 patients<br>Compression arch<br>Measurements of liver contour on 4DCT and MVCT                   | AC | (n = 15) No compression<br>M = 3.38 mm<br>SD = 1.59 mm<br>(n = 27) Compression<br>M = 2.13 mm<br>SD = 1.05 mm                                                                                                                                                                    | (n = 15) No compression<br>M = 3.48 mm<br>SD = 1.14 mm<br>(n = 27) Compression<br>M = 2.33 mm<br>SD = 1.22 mm                                                                                                                        | (n = 15) No compression<br>M = 9.83 mm<br>SD = 3.00 mm<br>(n = 27) Compression<br><b><u>M = 5.11 mm</u></b><br>SD = 2.05 mm                                                                                                                                      |
| Sevillano et al. 2020 [67]<br>13 patients<br>Compression shell<br>Measurements of fiducials in liver on CT and fluoroscopy | AC | Motion from inhale/exhale CT<br><b><u>M = 5.3 mm</u></b><br>SD = 4.1 mm<br>Fluoroscopy<br>M = 4.1 mm<br>SD = 2.1 mm                                                                                                                                                              | Motion from inhale/exhale CT<br>M = 3.7 mm<br>SD = 2.5 mm<br>Fluoroscopy<br>M = 1.9 mm<br>SD = 1.1 mm                                                                                                                                | Motion from inhale/exhale CT<br><b><u>M = 15.1 mm</u></b><br><b><u>SD = 6.9 mm</u></b><br>Fluoroscopy<br><b><u>M = 9.5 mm</u></b><br>SD = 3.6 mm                                                                                                                 |
| Shimohigashi et al. 2017 [61]<br>10 patients<br>Compression arch with shell<br>Measurements of fiducials in liver on CT    | AC | CT M = 2.4 mm SD = 2.2 mm<br>CBCT M = 2.3 mm SD = 2.3 mm                                                                                                                                                                                                                         | CT M = 1.7 mm SD = 0.8 mm<br>CBCT M = 1.2 mm SD = 0.7 mm                                                                                                                                                                             | CT <b><u>M = 5.3 mm</u></b> SD = 3.3 mm<br>CBCT M = 4.5 mm<br>SD = 3.8 mm                                                                                                                                                                                        |
| VanGelder et al. 2018 [64]<br>15 patients<br>Compression belt<br>Measurements of liver contour on 4DCT                     | AC | (n = 15) No compression<br>M = 4.7 mm<br>SD = 3.8 mm<br>(n = 15) Compression<br><b><u>M = 5.4 mm</u></b><br>SD = 4.2 mm                                                                                                                                                          | (n = 15) No compression<br>M = 0.7 mm<br>SD = 1.1 mm<br>(n = 15) Compression<br>M = 0.7 mm<br>SD = 1.0 mm                                                                                                                            | (n = 15) No compression<br>M = 8.7 mm<br>SD = 3.0 mm<br>(n = 15) Compression<br><b><u>M = 8.0 mm</u></b><br>SD = 3.8 mm                                                                                                                                          |

AC = Abdominal compression.

BH = Breath-hold.

M = Mean.

MM = Motion mitigation.

n = Number of patients.

SD = standard deviation.

\*Compression 1 = Positioned on the cephalic area between the subxiphoid and umbilicus.

Compression 2=Positioned on the caudal area between the subxiphoid and the umbilicus.

Compression 3=Positioned on the caudal umbilicus.

Measurements in bold and underlined are where motion &gt; 5 mm when motion mitigation applied.

same plane. For example, a BH study recorded a maximum superior-to-inferior measurement of 10.39 mm with kV imaging and 8.79 mm with ultrasound imaging [87], while a 2D cine MRI showed different values compared to a 4D MRI [66]. Finally, some studies may have underestimated errors by not considering initial bony match values in their final analysis [78,81], and some studies only analysed the final image before treatment delivery [74,82].

Limited patient experience was reported in the studies, and given the paucity of reports on patient input, all aspects, including comfort, experience, patient information, tolerability, and training, were collated. Overall, the information and training given to patients was the most reported aspect of patient experience. Seven studies mentioned a training session [37,76–79,81,85]. In one study, an information leaflet was given to patients [81]. In AC studies, one investigation emphasized the individual determination of belt pressure settings for each patient.

The settings were established before the patient experienced pain or discomfort and, as a result, were guided by the patient's subjective assessment rather than the physiological impact on the patient [62]. One AC belt study highlighted that several patients reported discomfort [64]. One AC belt study evaluated factors such as gender, age, body mass index (BMI), history of transarterial chemoembolization, history of liver resection, tumour area, number of tumours, and tumour size (diameter). The univariate analysis highlighted the significant impacts of gender and BMI on abdominal compression effectiveness [60]. In one study, a patient questionnaire found the compression corset to be well-tolerated, with no reported complaints or pain on average [39]. In BH, one assisted ABC study mentioned a personalised screening approach when deciding which type of BH to proceed with, e.g., EBH, DIBH, and IBH [71]. Without personalised screening, EBH was the optimal technique, with superior reproducibility and stability compared with DIBH and IBH.



**Table 4**  
Studies with on-treatment inter-fraction uncertainties > 5 mm.

| Author, year, study details                                                                                                          | MM | Reported inter-fraction uncertainties at treatment                                                                                          |                                                                                                                                            |                                                                                                                                              |
|--------------------------------------------------------------------------------------------------------------------------------------|----|---------------------------------------------------------------------------------------------------------------------------------------------|--------------------------------------------------------------------------------------------------------------------------------------------|----------------------------------------------------------------------------------------------------------------------------------------------|
|                                                                                                                                      |    | Anterior-posterior direction                                                                                                                | Right-left direction                                                                                                                       | Superior-inferior direction                                                                                                                  |
| Boda-Heggemann et al. 2019 [68]<br>16 patients<br>Assisted DIBH<br>Measurements of fiducials or liver contour on CBCT and ultrasound | BH | M = -0.2 mm<br><b><u>SD = 7.2 mm</u></b>                                                                                                    | M = 1.3 mm<br><b><u>SD = 5.7 mm</u></b>                                                                                                    | M = 1.3 mm<br><b><u>SD = 7.5 mm</u></b>                                                                                                      |
| Campbell et al. 2017 [62]<br>19 patients<br>Compression belt<br>Measurements of fiducials in pancreas on CBCT                        | AC | (n = 19) No compression<br>M = 7.3 mm<br>R = 3.5–18.2 mm<br>(n = 19) Compression <b><u>M = 5.3 mm</u></b><br>R = 1.9– <b><u>13.1 mm</u></b> | (n = 19) No compression<br>M = 5.3 m<br>R = 1.8–12.4 mm<br>(n = 19) Compression <b><u>M = 5.3 mm</u></b><br>R = 1.3– <b><u>13.7 mm</u></b> | (n = 19) No compression<br>M = 13.9 mm<br>R = 4.7–35.5 mm<br>(n = 19) Compression <b><u>M = 8.5 mm</u></b><br>R = 1.6– <b><u>17.1 mm</u></b> |
| Miura et al. 2021 [91]<br>17 patients<br>Unassisted EBH<br>Measurements of liver contour on CBCT                                     | BH | Non CECT<br>M = 0.8 mm<br>SD = 1.0 mm<br>CECT M = 1.4 mm<br>SD = 1.7 mm                                                                     | Non CECT<br>M = 0.6 mm<br>SD = 1.0 mm<br>CECT M = 1.2 mm<br>SD = 1.3 mm                                                                    | Non CECT<br>M = 2.5 mm<br>SD = 2.6 mm<br>CECT <b><u>M = 6.4 mm</u></b><br><b><u>SD = 6.4 mm</u></b>                                          |
| Naumann et al. 2020 [92]<br>7 patients<br>Unassisted DIBH<br>Measurements of liver contour on CBCT                                   | BH | M = -0.5 mm<br><b><u>SD = 6.1 mm</u></b><br>R = <b><u>-13.0–12.0 mm</u></b>                                                                 | M = 0.5 mm<br>SD = 3.6 mm<br>R = <b><u>-7.0–9.0 mm</u></b>                                                                                 | M = -1.5 mm<br>SD = <b><u>7.6 mm</u></b><br>R = <b><u>-25.0–12.0 mm</u></b>                                                                  |
| Placidi 2020 [93]<br>8 patients<br>Unassisted DIBH<br>Measurements of pancreas GTV on MRI                                            | BH | M = 0.0 mm SD = 3.5 mm                                                                                                                      | M = 1.5 mm <b><u>SD = 6.9 mm</u></b>                                                                                                       | M = 2.3 mm <b><u>SD = 7.6 mm</u></b>                                                                                                         |
| Tyagi 2021 [63]<br>10 patients<br>Compression belt<br>Measurements of pancreas GTV on MRI                                            | AC | M = 0.0 mm SD = 3.0 mm                                                                                                                      | M = -1.0 mm <b><u>SD = 9.0 mm</u></b>                                                                                                      | M = -1.0 mm <b><u>SD = 11.0 mm</u></b>                                                                                                       |

AC = Abdominal compression.

BH = Breath-hold.

CECT = Contrast enhanced computed tomography.

M = Mean.

MM = Motion mitigation.

R = Range.

SD = Standard deviation.

Measurements in bold and underlined are where motion > 5 mm when motion mitigation applied.

**Table 5**  
Studies with intra-fraction uncertainties > 5 mm.

| Lead author                                                                                                          | MM | Reported intra-fraction uncertainties at treatment |                      |                             |
|----------------------------------------------------------------------------------------------------------------------|----|----------------------------------------------------|----------------------|-----------------------------|
|                                                                                                                      |    | Anterior-posterior direction                       | Right-left direction | Superior-inferior direction |
| Zeng 2021 [88]<br>20 patients<br>Unassisted DIBH<br>Measurements of<br>fiducials in<br>pancreas on CBCT<br>and kV/kV | BH | <b><u>M = 6 mm</u></b> <b><u>R = 3–8 mm</u></b>    |                      |                             |

BH = Breath-hold.  
M = mean.  
MM = Motion mitigation.  
R = range.  
Measurements in bold and underlined are where motion > 5 mm when motion mitigation applied.

However, implementing preplanning screening demonstrated in 56 % of participants, DIBH or IBH demonstrated superior reproducibility and BH time compared with EBH [71]. Patient factors were also considered, and one assisted BH study found under rigorous breath-hold respiratory control, DIBH correlated with body weight and height [75]. The breath-hold durations required in all BH studies varied from 15 to 30 seconds, depending on the specific study requirements and techniques employed.

Discussion

Between January 2015 and February 2023, 40 studies assessed the effects of AC and BH in mitigating respiratory motion for patients with HPB and/or pancreatic malignancies. Without motion mitigation, it has been shown that respiratory motion can be in the order of centimetres [21,29,30]. The approaches varied widely, and no meta-analysis was performed due to study heterogeneity. Consequently, the results are presented narratively. No studies compared AC and BH. Six pre-treatment studies had motion greater than 5 mm in at least one plane, including three AC arch studies from the same centre [37,59,60], one AC shell study [67], one AC arch with shell study [67], and one AC belt study [64] (Table 3). In 3 of these 6 studies, the average motion only exceeded 5 mm by less than 0.3 mm. Considering the inter-fraction set-up uncertainties, those that reported a systematic error greater than 5 mm included 1 assisted DIBH study [68], 2 voluntary DIBH studies [92,93], 1 voluntary EBH study [91] and 2 AC belt studies [62,63] (Table 4). Inter-fraction set-up errors remain relevant when using motion mitigation approaches because couch shifts cannot always correct for variations in the breath-hold level or deformation caused by inconsistent compression. These findings highlight that AC can reduce motion but does not consistently do so for each patient, as seen in the pre-treatment session. BH can hold the patient in a phase of the breathing cycle; however, it is important to consider the inconsistency in inter-fraction errors, as shown in Tables 3 and 4.

There was variability in the IGRT structure selected to estimate uncertainties. In the 12 studies exhibiting motion, 3 matched fiducials [61,62,67] 8 matched the tumour/organ [37,59,60,63,64,91–93] and 1 matched to both [68]. The suitability of using match structures is a major clinical challenge when treating patients with HPB and pancreatic malignancies. These tumours are often not visible on X-ray imaging, necessitating a surrogate, such as the diaphragm. However, the distance between the tumour and the surrogate and the relative motion should be considered. Alternatively, fiducials may be used; however, they may migrate over time and require an interventional procedure. Centres may have MRI imaging for treating these patients, and four studies met the inclusion criteria for this review [39,63,66,93]. Although not captured in this review’s endpoints, these studies offer valuable insights into

treatment target movement, volume changes, and adaptive radiotherapy needs. However, small sample sizes and limited imaging techniques like cine imaging highlight the need for larger, more comprehensive studies. Centres should consider equipment availability and potential limitations when introducing or using motion management. Efforts should prioritize identifying and addressing the most significant sources of uncertainty first with a minimum of 30 patients, followed by fine-tuning the approach.

The most reported motion mitigation technique was DIBH (n = 20). Initially developed for breast cancer patients [49], DIBH remains most commonly used to reduce heart dose in left-sided cases, moving the treatment target away from critical structures [94]. In abdominal SBRT, BH aims to reduce respiratory-related tumour motion. Clinically, adapting DIBH for non-superficial lesions requires careful consideration, as this review and recent research on lung and lymphoma patients [48] underscore the importance of evaluating consistency from pre-treatment to treatment. With EBH, the patient is not forced out of their normal breathing pattern [46] and the consistency may be better, as, at rest, humans spend more of the breathing cycle in exhale [95,96]. EBH may also be used in conjunction with abdominal compression. In this review, 9 studies reported EBH, and the results look promising as only 1/9 studies reported uncertainties greater than 5 mm. However, the differentiation between deep inspiration/expiration and inspiration/expira-tion has not been explored enough. Caution should be taken, and a systematic review from 2021 categorizes these two techniques together [97], when in fact, the aim of both techniques is different. In a deep BH, the patient is being instructed out of their normal breathing cycle, whereas with EBH or IBH, the patient remains within their normal breathing cycle [46]. Moving forward, the term breath-hold should not be used interchangeably, and further research should investigate the nuances in the different approaches.

The duration of a BH is important, with variations spanning 15 to 30 seconds. One study shed light on the consistency of the BH over time when comparing different BH techniques [71]. It found that EBH was the optimal technique for a cohort of patients without personalised screening when assessing the tumour position and stability over time. However, upon introducing personalised screening, DIBH or IBH demonstrated superior reproducibility and BH durations [71]. Three of the 4 BH studies reporting inter-fraction uncertainties > 5 mm used a voluntary technique. Assessing whether using a machine to assist the patient into a BH improves reliability is an important future consideration in abdominal radiotherapy. Additionally, poor implementation of the technique may introduce bias in the results [46]. Only two studies used SGRT in BH [89,92], and the correlation between external and internal surfaces is still to be determined. It has not been explored when using AC. Intra-fraction motion can be dichotomised into two main components for BH: BH-to-BH variation and intra-BH variation [46]. However, the ESTRO-ACROP guideline was unavailable during the review’s conceptualization, so many included BH studies did not use this particular terminology, complicating interpretation. It appeared that 6 studies measured motion during a single and/or multiple BHs [68,69,87–90], 5 studies assessed motion between BHs [72,74,82,83,85], and 3 assessed both [76,77,84]. From this review, regardless of the component of intra-fraction BH motion assessed, only one study noted a motion of 6 mm, indicating low intra-fraction BH motion. Future studies should reference the recent guideline [46] to better facilitate comparisons.

Specifically reviewing the AC data, the type of equipment used appeared to yield slightly different results. Three arch studies, 1 shell study, 1 arch with shell study and 1 belt study illustrated motion > 5 mm at pre-treatment. The data suggested that the arch/shell technique may not minimise the motion as much as the AC belt. The 3 arch studies reporting motion > 5 mm were from the same centre, which may bias the findings. Nonetheless, this centre was able to give information on the impact of the position of the arch in reducing errors, and if positioned correctly, the arch can reduce motion to less than 6 mm in all planes



[37]. The inferior arch position was identified as the least effective in mitigating motion for HPB patients. However, centres must exercise caution when positioning the AC equipment too superiorly, as this may potentially interfere with the patient's ribs. Only one study addressed the level of compression applied [62]. There is no consensus on whether the maximum pressure tolerable for the patient should be used or if the compression should be adjusted for patient comfort. On-treatment only AC belt studies reported inter-fraction uncertainties greater than 5 mm [62,63]. Centres must plan consistent belt positioning for each fraction and adjust it if the patient's anatomy changes, such as weight loss or gain.

Tumour location is important, and the prevalence of errors in HPB patients is higher than in pancreatic patients (40 % versus 31 %). Specifically, within studies assessing pre-treatment motion, all 6 studies reporting motion greater than 5 mm were in HPB patients. [37,59–61,64,67]. Within the HPB patients, no studies assessed if the specific location of the HPB tumour impacted motion. This warrants further investigation as malignancies closer to the diaphragm dome may exhibit larger motion. Compared to HPB malignancies, pancreatic malignancies are further away from the dome of the diaphragm and may not be as impacted by respiratory motion. Alternatively, the motion may be mitigated in pancreatic patients due to the closer location of the compression device. AC equipment must be positioned below the ribs, which may impact pancreatic patients more. One study compared pancreatic motion with and without compression, and compression significantly reduced motion [39].

Many authors emphasize that motion mitigation should be tailored to the patient, but current research does not yet determine the best approach. The patient perspective is currently underemphasized when determining the optimal approach. In contrast, studies on breast cancer patients delve into various aspects such as thoracic and abdominal breathing techniques, home-based preparation for deep inspiration breath-hold (DIBH), and patient experiences [98]. For patients with abdominal malignancies undergoing motion mitigation, such explorations in comfort, experience, patient information, tolerability, and training remain lacking. The patient impact of undergoing an interventional procedure when using fiducials has not been explored. In AC, the discomfort was highlighted in two studies [62,64], and one study highlighted that gender and BMI affected the effectiveness of AC [60]; however, this finding is contradicted in a recent study, which showed that abdominal fat and BMI did not impact compression effectiveness [99]. In BH, personalised screening appeared to improve reproducibility [71], and one study highlighted that body weight and height impacted BH [75]. It has not been explored whether the patient is more comfortable taking a deep inspiration BH instead of holding their breath at exhale. Overall, AC and BH appear to be tolerated; however, further investigations, including a thorough exploration of the patient's perspective, are needed.

The systematic review did not include patient experience in its search terms, limiting information on these secondary endpoints to studies meeting the primary criteria. Therefore, it may not capture all available data on patient experiences with motion mitigation. While this systematic review has covered geometric uncertainties, notably motion and inter/intra-fraction errors, it has not addressed all sources of geometric errors, e.g., delineation, interobserver matching error, etc. Additionally, the review focused only on translational errors. The findings are limited by the variability in the approaches taken and the small patient cohorts, which impacts the generalizability of the results and precludes meta-analysis. To assess geometric uncertainties, it is recommended that more than 30 patients be analysed for meaningful statistical results [52]. The results underscored a notable variability in the calculating and reporting uncertainties, with a particularly significant underreporting of random errors. Given that random errors in SBRT treatments often manifest behaviour similar to systematic errors [52], and with the increasing utilisation of SBRT, it is imperative to address these errors in future analyses. The findings also suggested that

discrepancies in error measurements arise when employing different imaging modalities or when estimating errors in distinct imaging planes on identical images.

## Conclusion

This systematic review of 40 studies from January 2015 to February 2023 assessed AC and BH effectiveness in mitigating respiratory motion and errors in HPB and/or pancreatic radiotherapy patients. Among the 40 studies, there was significant heterogeneity and generally poor quality. The results indicate AC's motion-reducing capabilities and BH's ability to hold the patient in a phase of the breathing cycle. The aim of each technique slightly differs, as do the issues that arise when utilising them. AC appears inconsistent between patients and BH varies from pre-treatment and between fractions. No comparison has been made between the two techniques. The importance of patient perspectives has been understated, and there is a noticeable gap in understanding which motion mitigation technique suits individual patients best. This review serves as a starting point for future research considerations, with studies needing to include more than 30 patients, adhere to standard reporting guidance, and incorporate the patient perspective. Future efforts should focus on personalizing motion management to deliver precise treatment and tailoring approaches to both technical requirements and patient-specific needs.

## CRedit authorship contribution statement

**Amanda Webster:** Writing – original draft, Visualization, Validation, Software, Resources, Project administration, Methodology, Investigation, Funding acquisition, Formal analysis, Data curation, Conceptualization. **Yemurai Mundora:** Writing – review & editing, Validation, Methodology, Investigation, Formal analysis, Data curation, Conceptualization. **Catharine H. Clark:** Writing – review & editing, Visualization, Validation, Supervision, Methodology, Formal analysis, Conceptualization. **Maria A. Hawkins:** Writing – review & editing, Supervision, Formal analysis, Conceptualization.

## Declaration of competing interest

The authors declare that they have no known competing financial interests or personal relationships that could have appeared to influence the work reported in this paper.

## Acknowledgment

This work was supported by the Radiation Research Unit at the Cancer Research UK City of London Centre Award [C7893/A28990].

MAH is supported by the National Institute for Health and Care Research (NIHR) Biomedical Research Centre (BRC) at University College London Hospitals NHS Foundation Trust (UCLH).

the authors would like to acknowledge the support of William Henderson in the searching process.

## Declaration of competing interest

None.

## Appendix A. Supplementary data

Supplementary data to this article can be found online at <https://doi.org/10.1016/j.radonc.2024.110581>.

## References

- [1] EUROCARE. <https://www.eurocare.it/Publications/tabid/61/Default.aspx#eu5>. 2007 [cited 2023].
- [2] England, P.H. *National statistics Cancer survival in England for patients diagnosed between 2014 and 2018, and followed up to 2019*. 2021; Available from: <https://www.gov.uk/government/statistics/cancer-survival-in-england-for-patients->

- diagnosed-between-2014-and-2018-and-followed-up-until-2019/cancer-survival-in-england-for-patients-diagnosed-between-2014-and-2018-and-followed-up-to-2019.
- [3] Alrabiah K, et al. The evolving role of radiation therapy as treatment for liver metastases. *J National Cancer Center* 2022;2:183–7.
  - [4] Chen CP. Role of radiotherapy in the treatment of hepatocellular carcinoma. *J Clin Transl Hepatol* 2019;7:183–90.
  - [5] Hall WA, Goodman KA. Radiation therapy for pancreatic adenocarcinoma, a treatment option that must be considered in the management of a devastating malignancy. *Radiat Oncol* 2019;14:114.
  - [6] Rutenberg MS, Nichols RC. Proton beam radiotherapy for pancreas cancer. *J Gastrointest Oncol* 2020;11:166–75.
  - [7] Wang N, et al. Progress in radiotherapy for cholangiocarcinoma. *Front Oncol* 2022;12:868034.
  - [8] Shanker MD, et al. Stereotactic ablative radiotherapy for hepatocellular carcinoma: a systematic review and meta-analysis of local control, survival and toxicity outcomes. *J Medical ImagingRadiat Oncol* 2021;65:956–68.
  - [9] Petrelli F, et al. Stereotactic body radiotherapy for colorectal cancer liver metastases: a systematic review. *Radiother Oncol* 2018;129:427–34.
  - [10] Mahadevan A, et al. Stereotactic Body Radiotherapy (SBRT) for liver metastasis – clinical outcomes from the international multi-institutional RSSearch® patient registry. *Radiat Oncol* 2018;13:26.
  - [11] Petrelli F, et al. Stereotactic body radiation therapy for locally advanced pancreatic cancer: a systematic review and pooled analysis of 19 trials. *Int J Radiat Oncol Biol Phys* 2017;97:313–22.
  - [12] Vornhulz M, et al. Role of stereotactic body radiation in the enhancement of the quality of life in locally advanced pancreatic adenocarcinoma: a systematic review. *Radiat Oncol* 2022;17:108.
  - [13] Brock KK. Imaging and image-guided radiation therapy in liver cancer. *Semin Radiat Oncol* 2011;21:247–55.
  - [14] Chaudhary V, Bano S. Imaging of the pancreas: recent advances. *Indian J Endocrinol Metab* 2011;15:S25–32.
  - [15] Nadarevic T, et al. Magnetic resonance imaging for the diagnosis of hepatocellular carcinoma in adults with chronic liver disease. *Cochrane Database Syst Rev* 2022;5:CD014798.
  - [16] Nadarevic T, et al. Computed tomography for the diagnosis of hepatocellular carcinoma in adults with chronic liver disease. *Cochrane Database Syst Rev* 2021;10:CD013362.
  - [17] Tummala P, Junaidi O, Agarwal B. Imaging of pancreatic cancer: An overview. *J Gastrointest Oncol* 2011;2:168–74.
  - [18] Shadad AK, et al. Gastrointestinal radiation injury: symptoms, risk factors and mechanisms. *World J Gastroenterol* 2013;19:185–98.
  - [19] Dhont J, et al. Image-guided radiotherapy to manage respiratory motion: lung and liver. *Clin Oncol* 2020;32:792–804.
  - [20] Keall PJ, et al. The management of respiratory motion in radiation oncology report of AAPM task group 76. *Med Phys* 2006;33:3874–900.
  - [21] Yoganathan SA, et al. Magnitude, impact, and management of respiration-induced target motion in radiotherapy treatment: a comprehensive review. *Journal of medical physics* 2017;42:101–15.
  - [22] Li H, et al. AAPM Task Group Report 290: Respiratory motion management for particle therapy. *Med Phys* 2022;49:e50–81.
  - [23] Bertholet J, et al. Real-time intrafraction motion monitoring in external beam radiotherapy. *Phys Med Biol* 2019;64:15TR01.
  - [24] Case RB, et al. Inter- and intrafraction variability in liver position in non-breath-hold stereotactic body radiotherapy. *Int J Radiat Oncol Biol Phys* 2009;75:302–8.
  - [25] Dhont J, et al. The long- and short-term variability of breathing induced tumor motion in lung and liver over the course of a radiotherapy treatment. *Radiother Oncol* 2018;126:339–46.
  - [26] Doi Y, et al. Quantifying esophageal motion during free-breathing and breath-hold using fiducial markers in patients with early-stage esophageal cancer. *PLoS ONE* 2018;13:e0198844.
  - [27] Hoffmann L, et al. Setup strategies and uncertainties in esophageal radiotherapy based on detailed intra- and interfractional tumor motion mapping. *Radiother Oncol* 2019;136:161–8.
  - [28] Brandner ED, et al. Motion management strategies and technical issues associated with stereotactic body radiotherapy of thoracic and upper abdominal tumors: a review from NRG oncology. *Med Phys* 2017;44:2595–612.
  - [29] Burton A, et al. Adoption of respiratory motion management in radiation therapy. *Phys Imaging Radiat Oncol* 2022;24:21–9.
  - [30] Mostafaei F, et al. Variations of MRI-assessed peristaltic motions during radiation therapy. *PLoS One* 2018;13:e0205917.
  - [31] Rodríguez-Romero R, Castro-Tejero P. The influence of respiratory motion on CT image volume definition. *Med Phys* 2014;41:041701.
  - [32] Gargett M, et al. Clinical impact of removing respiratory motion during liver SABR. *Radiat Oncol* 2019;14 (p. N.PAG-N.PAG).
  - [33] Velec M, et al. Effect of breathing motion on radiotherapy dose accumulation in the abdomen using deformable registration. *Int J Radiat Oncol Biol Phys* 2011;80:265–72.
  - [34] Eccles CL, et al. Comparison of liver tumor motion with and without abdominal compression using cine-magnetic resonance imaging. *Int J Radiat Oncol Biol Phys* 2011;79:602–8.
  - [35] Heinzerling JH, et al. Four-dimensional computed tomography scan analysis of tumor and organ motion at varying levels of abdominal compression during stereotactic treatment of lung and liver. *Int J Radiat Oncol Biol Phys* 2008;70:1571–8.
  - [36] Wunderink W, et al. Reduction of respiratory liver tumor motion by abdominal compression in stereotactic body frame, analyzed by tracking fiducial markers implanted in liver. *Int J Radiat Oncol Biol Phys* 2008;71:907–15.
  - [37] Hu Y, et al. 4D-CT scans reveal reduced magnitude of respiratory liver motion achieved by different abdominal compression plate positions in patients with intrahepatic tumors undergoing helical tomotherapy. *Med Phys* 2016;43:4335.
  - [38] Lovelock DM, et al. The effectiveness of a pneumatic compression belt in reducing respiratory motion of abdominal tumors in patients undergoing stereotactic body radiotherapy. *Technol Cancer Res Treat* 2014;13:259–67.
  - [39] Schneider S, et al. Reduction of intrafraction pancreas motion using an abdominal corset compatible with proton therapy and MRI. *Clinical and Translational Radiation Oncology* 2023;38:111–6.
  - [40] Ami K, et al. Proton radiotherapy as a treatment strategy to increase survival in locally advanced pancreatic cancer in the body and tail: a retrospective study. *Radiat Oncol* 2023;18:131.
  - [41] Ostyn M, Weiss E, Rosu-Bubulac M. Respiratory cycle characterization and optimization of amplitude-based gating parameters for prone and supine lung cancer patients. *Biomed Phys Eng Express* 2020;6:035002.
  - [42] Kim YS, et al. Differences in abdominal organ movement between supine and prone positions measured using four-dimensional computed tomography. *Radiother Oncol* 2007;85:424–8.
  - [43] Hashimoto S, et al. Effect of a device-free compressed shell fixation method on hepatic respiratory movement: analysis for respiratory amplitude of the liver and internal motions of a fiducial marker. *Pract Radiat Oncol* 2019;9:E149–55.
  - [44] Eccles CL, et al. Interfraction liver shape variability and impact on GTV position during liver stereotactic radiotherapy using abdominal compression. *Int J Radiat Oncol Biol Phys* 2011;80:938–46.
  - [45] Daly M, et al. Radiotherapy respiratory motion management in hepatobiliary and pancreatic malignancies: a systematic review of patient factors influencing effectiveness of motion reduction with abdominal compression. *Acta Oncologica* 2022;61:833–41.
  - [46] Aznar MC, et al. ESTRO-ACROP guideline: recommendations on implementation of breath-hold techniques in radiotherapy. *Radiother Oncol* 2023;185:109734.
  - [47] Vakaeet V, et al. Prolonging deep inspiration breath-hold time to 3 min during radiotherapy, a simple solution. *Clin Transl Radiat Oncol* 2021;28:10–6.
  - [48] Hoffmann L, et al. Repeated deep-inspiration breath-hold CT scans at planning underestimate the actual motion between breath-holds at treatment for lung cancer and lymphoma patients. *Radiother Oncol* 2023;188.
  - [49] Anastasi G, et al. Patterns of practice for adaptive and real-time radiation therapy (POP-ART RT) part I: intra-fraction breathing motion management. *Radiotherapy and Oncology : J European Society for Therapeutic Radiology and Oncology* 2020;153:79–87.
  - [50] Zhang Y, et al. A survey of practice patterns for real-time intrafractional motion-management in particle therapy. *Phys Imaging Radiat Oncol* 2023;26:100439.
  - [51] Ball HJ, et al. Results from the AAPM Task Group 324 respiratory motion management in radiation oncology survey. *J Appl Clin Med Phys* 2022;23:e13810.
  - [52] Tudor GSJ, et al. *Geometric uncertainties in daily online IGRT: refining the CTV-PTV margin for contemporary photon radiotherapy*. British Institute of Radiology 2020.
  - [53] Radiologists, T.R.C.o., 2021 *On target 2: updated guidance for image-guided radiotherapy*.
  - [54] Jayaprakasam VS, et al. Role of imaging in esophageal cancer management in 2020: update for radiologists. *AJR Am J Roentgenol* 2020;215:1072–84.
  - [55] Higgins JPT, T.J., Chandler J, Cumpston M, Li T, Page MJ, Welch VA (editors), *Cochrane Handbook for Systematic Reviews of Interventions version 6.4 (updated August 2023)*, ed. Cochrane. 2023.
  - [56] Campbell M, et al. Synthesis without meta-analysis (SWiM) in systematic reviews: reporting guideline. *BMJ* 2020;368:l6890.
  - [57] Chu KY, et al. Impact of abdominal compression on setup error and image matching during radical abdominal radiotherapy. *Technical Innovations and Patient Support in Radiation Oncology* 2019;12:28–33.
  - [58] Dreher C, et al. Evaluation of the tumor movement and the reproducibility of two different immobilization setups for image-guided stereotactic body radiotherapy of liver tumors. *Radiat Oncol* 2018;13:15.
  - [59] Hu Y, et al. Clinical benefits of new immobilization system for hypofractionated radiotherapy of intrahepatic hepatocellular carcinoma by helical tomotherapy. *Medical Dosimetry* 2017;42:37–41.
  - [60] Hu Y, et al. Magnitude and influencing factors of respiration-induced liver motion during abdominal compression in patients with intrahepatic tumors. *Radiat Oncol* 2017;12:9.
  - [61] Shimohigashi Y, et al. Tumor motion changes in stereotactic body radiotherapy for liver tumors: an evaluation based on four-dimensional cone-beam computed tomography and fiducial markers. *Radiat Oncol* 2017;12:61.
  - [62] Campbell WG, et al. An evaluation of motion mitigation techniques for pancreatic SBRT. *Radiother Oncol* 2017;124:168–73.
  - [63] Tyagi N, et al. *Feasibility of ablative stereotactic body radiation therapy of pancreas cancer patients on a 1.5 Tesla magnetic resonance-linac system using abdominal compression*. Physics & Imaging Radiation Oncology 2021;19:53–9.
  - [64] Van Gelder R, et al. Experience with an abdominal compression band for radiotherapy of upper abdominal tumours. *J Med Radiat Sci* 2018;65:48–54.
  - [65] Yorke E, et al. Kilovoltage imaging of implanted fiducials to monitor intrafraction motion with abdominal compression during stereotactic body radiation therapy for gastrointestinal tumors. *Int J Radiat Oncol Biol Phys* 2016;95:1042–9.
  - [66] Grimbergen G, et al. Intrafraction pancreatic tumor motion patterns during ungated magnetic resonance guided radiotherapy with an abdominal corset. *Physics and Imaging in Radiation Oncology* 2022;21:1–5.

- [67] Sevillano D, et al. Definition of internal target volumes based on planar X-ray fluoroscopic images for lung and hepatic stereotactic body radiation therapy. Comparison to inhale/exhale CT technique. *J Appl Clin Med Phys* 2020;21:56–64.
- [68] Boda-Heggemann J, et al. Ultrasound-based repositioning and real-time monitoring for abdominal SBRT in DIBH. *Physica Medica* 2019;65:46–52.
- [69] Brown E, et al. Intrafraction cone beam computed tomography verification of breath hold during liver stereotactic radiation therapy. *J Med Radiat Sci* 2021;68: 52–9.
- [70] Choi GW, et al. Assessment of setup uncertainty in hypofractionated liver radiation therapy with a breath-hold technique using automatic image registration-based image guidance. *Radiat Oncol* 2019;14:9.
- [71] Farrugia B, et al. A prospective trial demonstrating the benefit of personalized selection of breath-hold technique for upper-abdominal radiation therapy using the active breathing coordinator. *Int J Radiat Oncol Biol Phys* 2021;111:1289–97.
- [72] Fu H-J, et al. Liver-directed stereotactic body radiotherapy can be reliably delivered to selected patients without internal fiducial markers-a case series. *J Chinese Medical Association : JCMSA* 2022;85:1028–32.
- [73] Han-Oh S, et al. *Geometric reproducibility of fiducial markers and efficacy of a patient-specific margin design using deep inspiration breath hold for stereotactic body radiation therapy for pancreatic cancer*. *Advances Radiation Oncology* 2021;6.
- [74] Hill CS, et al. Fiducial-based image-guided SBRT for pancreatic adenocarcinoma: does inter- and intra-fraction treatment variation warrant adaptive therapy? *Radiat Oncol* 2021;16.
- [75] Huang TJ, et al. Impact of breath-hold level on positional error aligned by stent/Lipiodol in Hepatobiliary radiotherapy with breath-hold respiratory control. *Bmc Cancer* 2020;20:9.
- [76] Kawahara D, et al. Interfractional diaphragm changes during breath-holding in stereotactic body radiotherapy for liver cancer. *Reports of Practical Oncology and Radiotherapy* 2018;23:84–90.
- [77] Lens E, et al. Considerable pancreatic tumor motion during breath-holding. *Acta Oncologica* 2016;55:1360–8.
- [78] Lu L, et al. Intra- and inter-fractional liver and lung tumor motions treated with SBRT under active breathing control. *J Appl Clin Med Phys* 2018;19:39–45.
- [79] Lu L, et al. Dosimetric assessment of patient-specific breath-hold reproducibility on liver motion for SBRT planning. *J Appl Clin Med Phys* 2020;21:77–83.
- [80] Mast M, et al. Two years' experience with inspiration breath-hold in liver SBRT. *Technical Innovations and Patient Support in Radiation Oncology* 2018;7:1–5.
- [81] Nakamura M, et al. Interfraction positional variation in pancreatic tumors using daily breath-hold cone-beam computed tomography with visual feedback. *J Applied Clinical Medical Physics / American College of Medical Physics* 2015;16: 5123.
- [82] Oliver PAK, et al. Influence of intra- and interfraction motion on planning target volume margin in liver stereotactic body radiation therapy using breath hold. *Adv Radiation Oncology* 2021;6:100610.
- [83] Qiu JJ, et al. The feasibility and efficiency of volumetric modulated arc therapy-based breath control stereotactic body radiotherapy for liver tumors. *Technol Cancer Res Treat* 2016;15:674–82.
- [84] Sasaki M, et al. Positional repeatability and variation in internal and external markers during volumetric-modulated arc therapy under end-exhalation breath-hold conditions for pancreatic cancer patients. *J Radiat Res* 2020;61:755–65.
- [85] Stick LB, et al. Intrafractional fiducial marker position variations in stereotactic liver radiotherapy during voluntary deep inspiration breath-hold. *Br J Radiol* 2020; 93:20200859.
- [86] Teboh RF, et al. Setup management for stereotactic body radiation therapy of patients with pancreatic cancer treated via the breath-hold technique. *Pract Radiat Oncol* 2020;10:e280–9.
- [87] Vogel L, et al. Intra-breath-hold residual motion of image-guided DIBH liver-SBRT: an estimation by ultrasound-based monitoring correlated with diaphragm position in CBCT. *Radiother Oncol* 2018;129:441–8.
- [88] Zeng C, et al. Accuracy and efficiency of respiratory gating comparable to deep inspiration breath hold for pancreatic cancer treatment. *J Appl Clin Med Phys* 2021;22:218–25.
- [89] Zeng C, et al. Intrafraction accuracy and efficiency of a surface imaging system for deep inspiration breath hold during ablative gastrointestinal cancer treatment. *J Appl Clin Med Phys* 2022;23:e13740.
- [90] Zeng C, et al. Intrafraction tumor motion during deep inspiration breath hold pancreatic cancer treatment. *J Appl Clin Med Phys* 2019;20:37–43.
- [91] Miura H, et al. Impact on liver position under breath-hold by computed tomography contrast agents in stereotactic body radiotherapy of liver cancer. *Reports of Practical Oncology and Radiotherapy* 2021;26:1035–44.
- [92] Naumann P, et al. Feasibility of optical surface-guidance for position verification and monitoring of stereotactic body radiotherapy in deep-inspiration breath-hold. *Front Oncol* 2020;10:573279.
- [93] Placidi L, et al. On-line adaptive MR guided radiotherapy for locally advanced pancreatic cancer: clinical and dosimetric considerations. *Technical Innovations and Patient Support in Radiation Oncology* 2020;15:15–21.
- [94] Lu Y, et al. Comparison of deep inspiration breath hold versus free breathing in radiotherapy for left sided breast cancer. *Front Oncol* 2022;12:845037.
- [95] Shakhli MFM, Wahab AA, Salim MIM. Assessment of inspiration and expiration time using infrared thermal imaging modality. *Infrared Phys Technol* 2019;99: 129–39.
- [96] Hult P, Wranne B, Ask P. A bioacoustic method for timing of the different phases of the breathing cycle and monitoring of breathing frequency. *Med Eng Phys* 2000;22: 425–33.
- [97] Sharma M, et al. A systematic review and meta-analysis of liver tumor position variability during SBRT using various motion management and IGRT strategies. *Radiotherapy and oncology : J European Society for Therapeutic Radiology and Oncology* 2022;166:195–202.
- [98] Professor Heidi Probst, J.U., Keeley Rosbottom, Dr Maria Burton, Mel Lindley, Helen Clough, Jane Barry, Russ Mather, Jon Willis. *RESPIRE*. [cited 2023 19/07/23]; Available from: <https://respire.org.uk/>.
- [99] Daly M, et al. *Feasibility of abdominal fat quantification on MRI and impact on effectiveness of abdominal compression for radiotherapy motion management*. *Technical innovations & patient support. Radiat Oncol* 2024;29.